

NEET PG 2025

**Surgery Previous Year
Questions with
Solutions**

TUTORIALS

Surgery

Question 1

Clinical question

A 65-year-old male with a stab injury to the abdomen presents to the casualty. Examination reveals abdominal tenderness and guarding. Which of the following is the next best step in management?

Options:

- A) Peritoneal wash
- B) Emergency laparotomy
- C) Ultrasound of the abdomen
- D) CT abdomen

Correct answer: Emergency laparotomy

Question 2

Clinical question

A 25-year-old with a 5-year history of unilateral varicose veins on the left leg presents to the surgery OPD as shown below. Identify the correct statement regarding this condition.



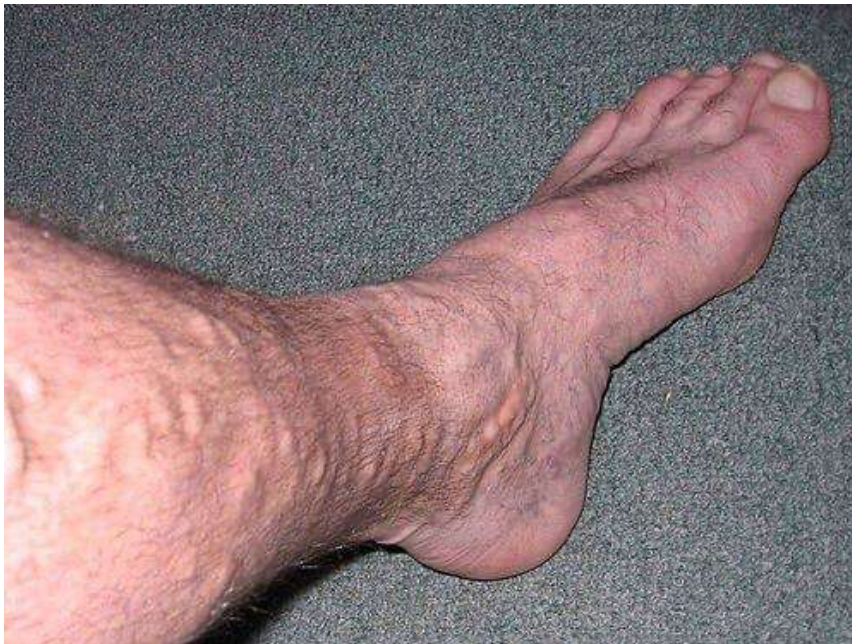

Options:

- A) The most common cause is pelvic tumours
- B) Graded as C6
- C) Recommended treatment is sclerotherapy in all cases
- D) It can lead to eczema and pigmentation

Correct answer: D) It can lead to eczema and pigmentation

Question 3

Clinical question

Identify the stage of breast cancer depicted in the image below.



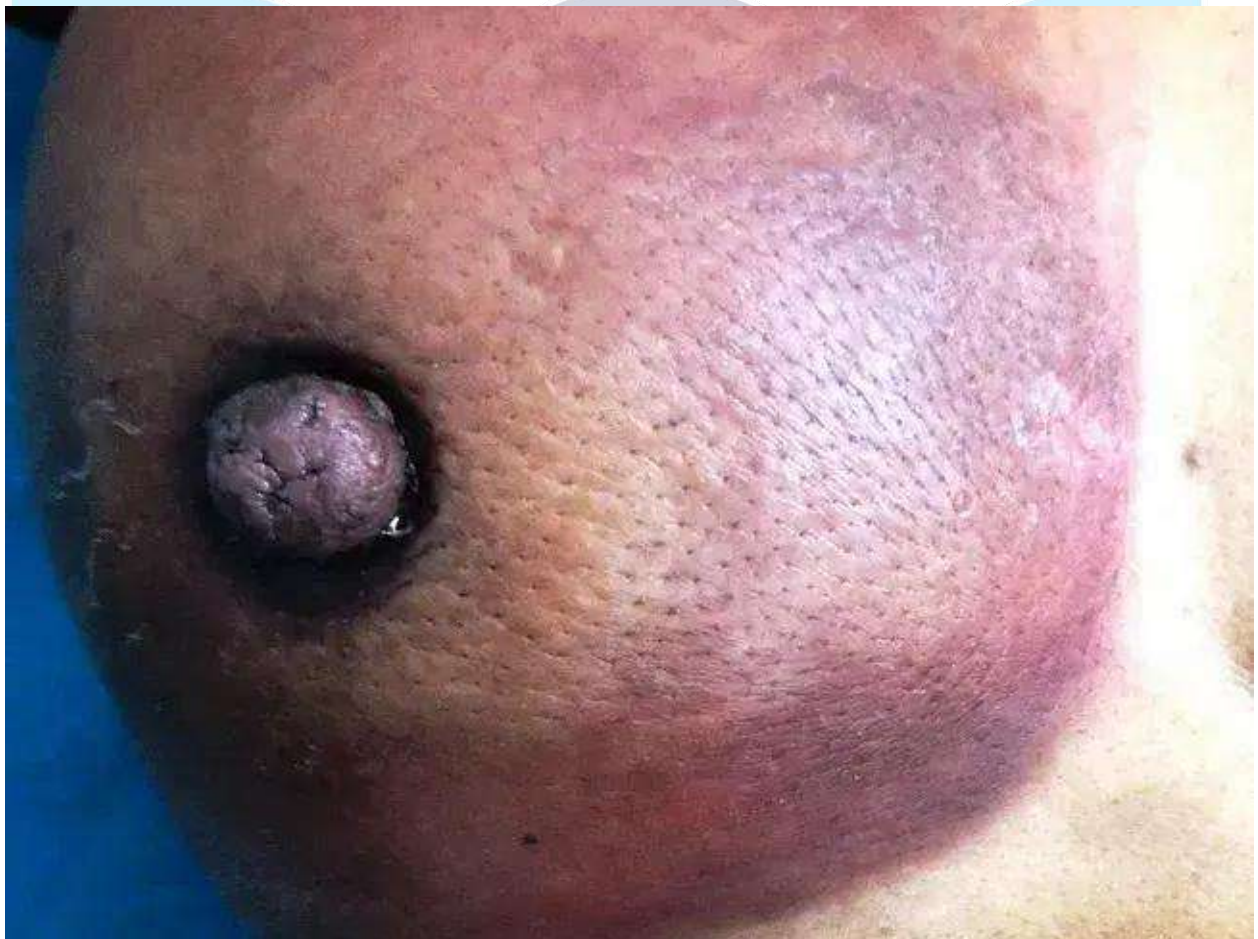

Options:

- A) T4b
- B) T4d
- C) T4c
- D) T3

Correct answer: B) T4D

Question 4

Non-clinical question

The fistula marked in the image given below is of which type according to the Park classification?



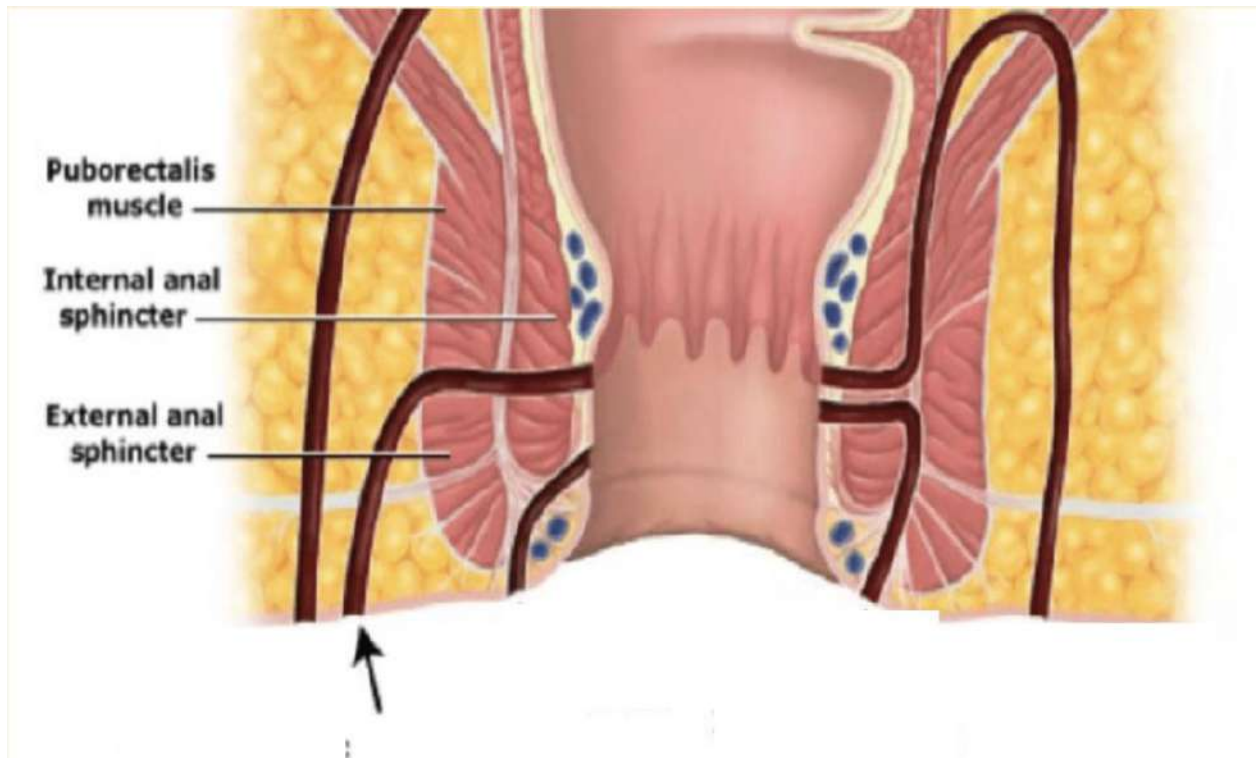

Options:

- A) Transsphincteric
- B) Intersphincteric
- C) Suprasphincteric
- D) Extrasphincteric

Correct answer: A) Transsphincteric

Question 5

Non-clinical question

Identify the type of knot shown in the image.



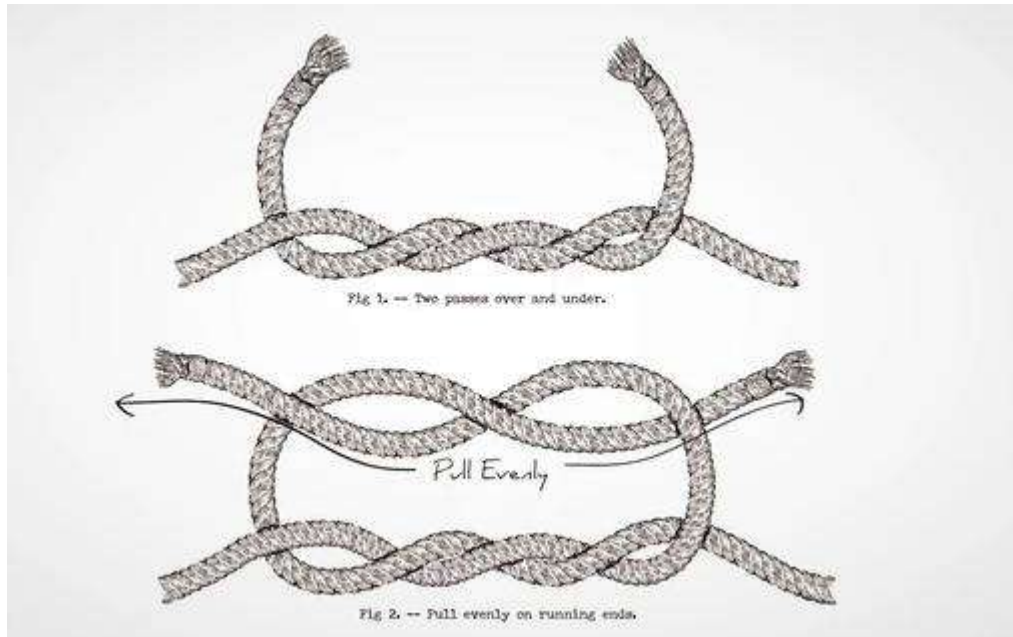

Options:

- A) Surgeon's knot
- B) Granny's knot
- C) Square knot
- D) Slip knot

Correct answer: A) Surgeon's knot

Question 6

Non-clinical question

Identify the type of suture material shown in the image



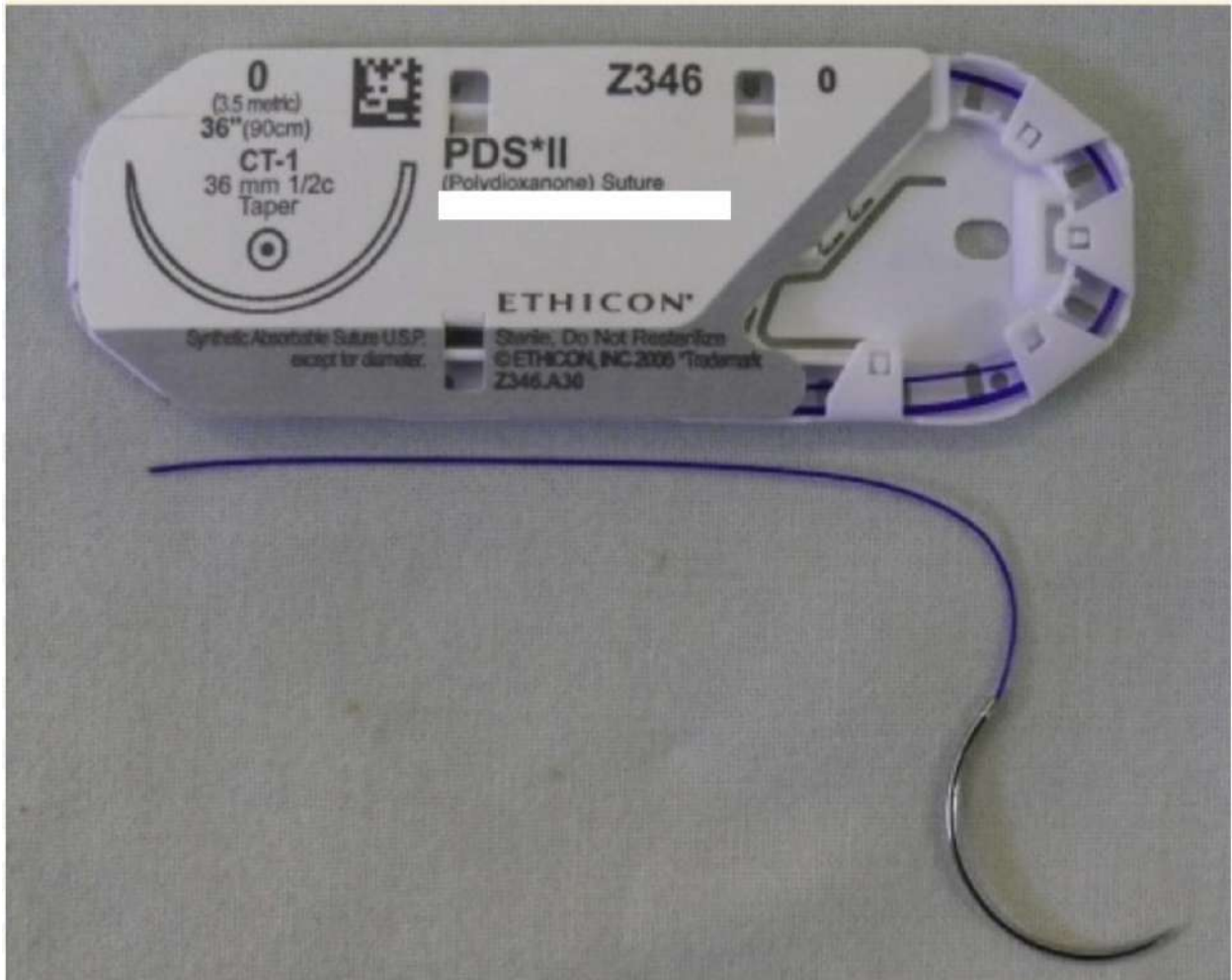

Options:

- A) Monofilament
- B) Polyfilament
- C) Organic
- D) Braided

Correct answer: A) Monofilament

Question 7

Clinical question

A 25-year-old patient had an RTA and was initially conscious but later became unconscious and subsequently died. On postmortem examination, multiple petechial haemorrhages were seen in the corpus callosum, but no significant findings were seen on CT brain. What is the most likely diagnosis?

Options:

- A) Subarachnoid hemorrhage
- B) Diffuse axonal injury
- C) Subdural hematoma
- D) Extradural hematoma

Options: B) Diffuse axonal injury

Question 8

Non-clinical question

Identify the type of bile duct injury shown in the image based on the Strasberg classification.



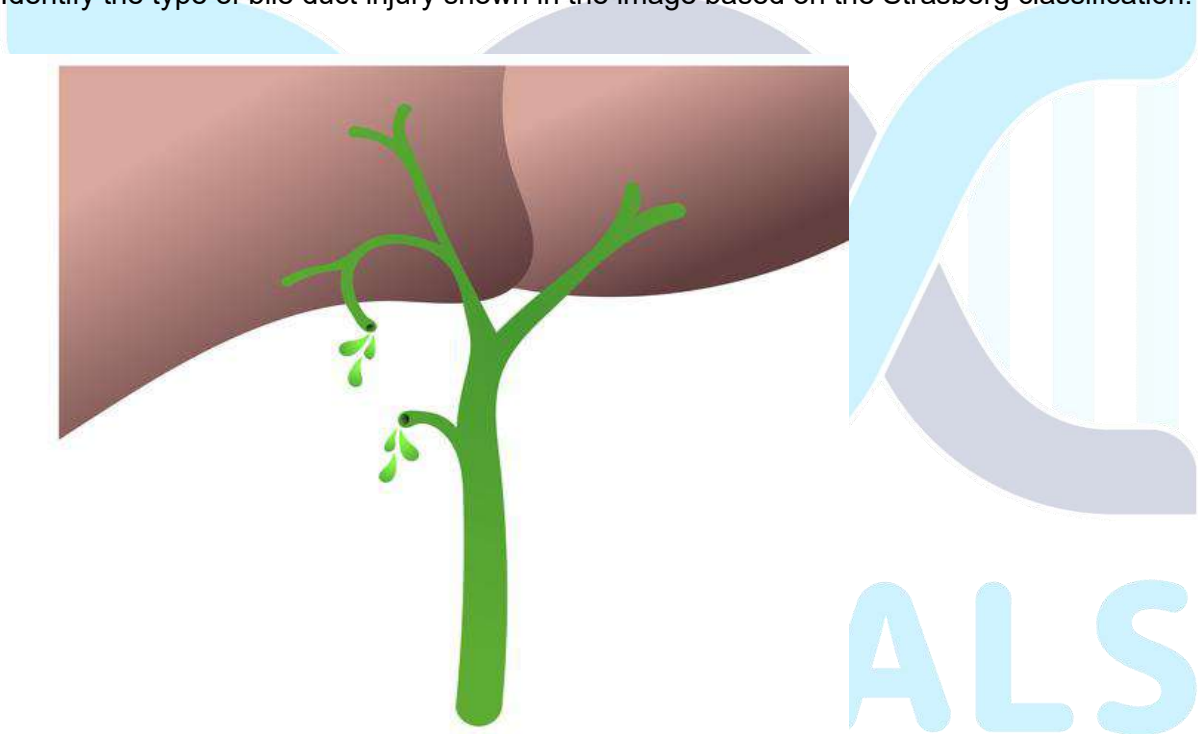

Options:

- A) Type A
- B) Type B
- C) Type C
- D) Type D

Correct answer: A) Type A

Question 9

Clinical question

A patient with jaundice, anorexia, and weight loss for 2 months. The gall bladder is palpable, soft and non-tender. What is the most likely diagnosis?

Options:

- A) Hepatocellular carcinoma
- B) Gall bladder cancer
- C) Pancreatic head cancer
- D) Choledocholithiasis

Correct answer: C) Pancreatic head cancer

Question 10

Clinical question

A 40-year-old had the following structure resected. Which of the following complications can be seen 4 days later?



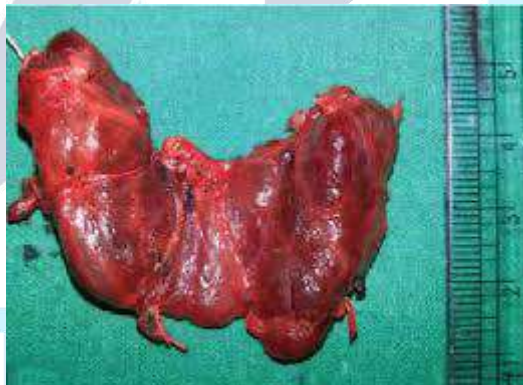

Options:

- A) Deviation of the angle of the mouth
- B) Carpopedal spasm
- C) Neck hematoma
- D) Migratory thrombophlebitis

Correct answer: B) Carpopedal spasm

Question 11

Non-clinical question

What is true about the procedure shown in the image?



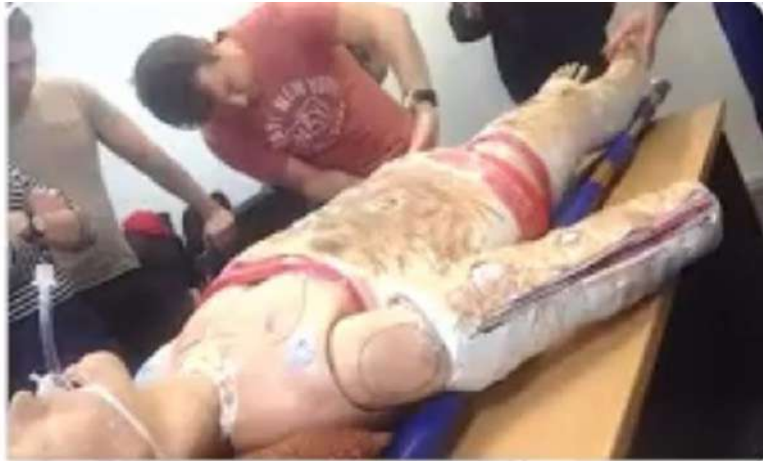

Options:

- A) Done in circumferential burns
- B) The image shows a skin graft
- C) Done for quick healing
- D) Incisions on the upper limb are done to avoid major vessels

Correct answer: A) Done in circumferential lesions

Question 12

Clinical question

A 7-year-old boy presents with progressive non-retractable foreskin and tense, white preputial skin. What is the diagnosis?



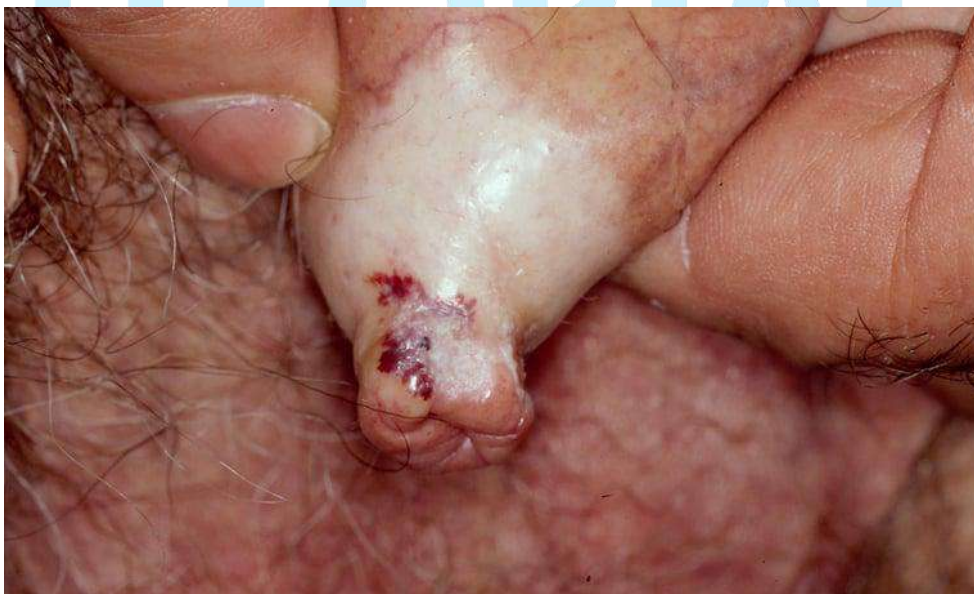

Options:

- A) Recurrent balanoposthitis
- B) Urethral meatus stenosis
- C) Paraphimosis
- D) Balanitis xerotica obliterans

Correct answer: D) Balanitis xerotica obliterans

For more PYQs – Sign up on the DocTutorials App Now!

Website: <https://www.doctutorials.com/plans>

Play store: <https://zcu.io/3jPK>

App store: <https://apple.co/2Zmm9jr>

